Female\Cardio_Vascular



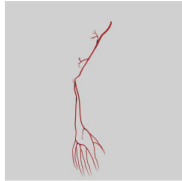

female_arteries_armL



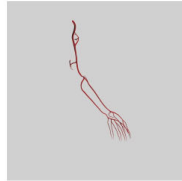

female_arteries_armR



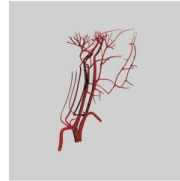

female_arteries_head_thoracic



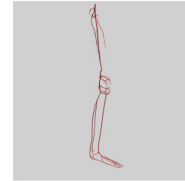

female_arteries_legL



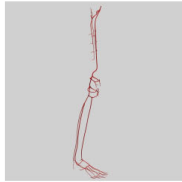

female_arteries_legR



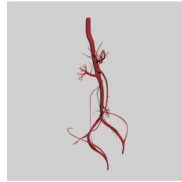

female_arteries_torso



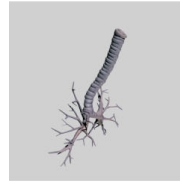

female_bronchus



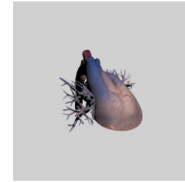

female_heart



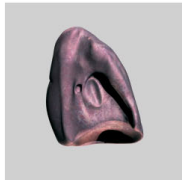

female_lung_L



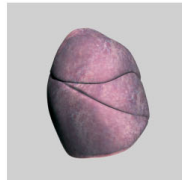

female_lung_R



female_trachea



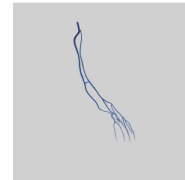

female_veins_armL



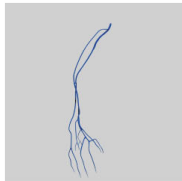

female_veins_armR



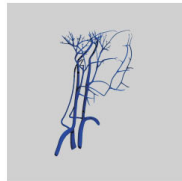

female_veins_head_thoracic



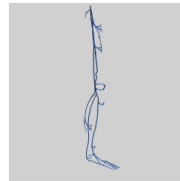

female_veins_legL



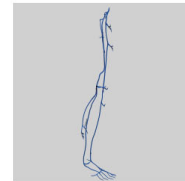

female_veins_legR

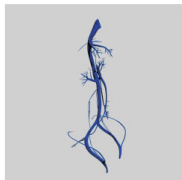

female_veins_torso

Female\Digestive



female_esophagus



female_gall_bladder



female_large_intestine



female_liver



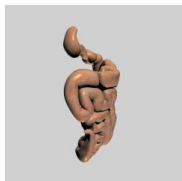

female_small_intestine



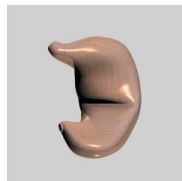

female_stomach

female_tongue

Female\Endocrine



female_adrenal_glands



female_ovaries



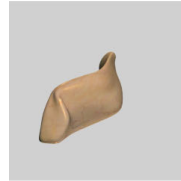

female_pancreas



female_pineal_gland



female_pituitary_gland

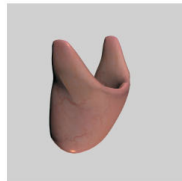

female_thyroid_gland

Female\Lymphatic



female_lymph_nodes_hi



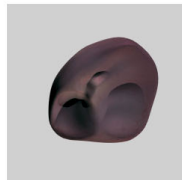

female_spleen



female_thymus

female_tonsils

Female\Musculature



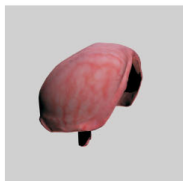

female_abdominal_diaphragm



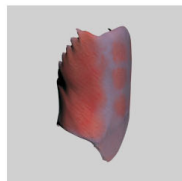

female_abdominal_external



female_abdominal_internal



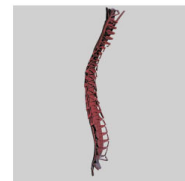

female_back_deep



female_back_intermediate



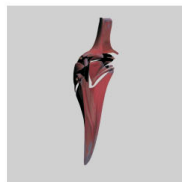

female_back_superficial



female_cartilage_ligaments_armL



female_cartilage_ligaments_armR



female_cartilage_ligaments_legL



female_cartilage_ligaments_legR



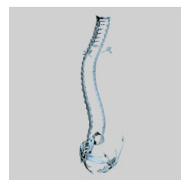

female_cartilage_ligaments_torso



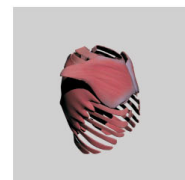

female_chest

Dosch 3D: Human Anatomy

Female



female_face



female_foot_musclesL



female_foot_musclesR



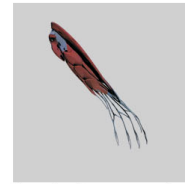

female_forearm_anterior_musclesL



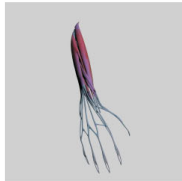

female_forearm_anterior_musclesR



female_forearm_deep_musclesL



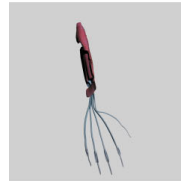

female_forearm_deep_musclesR



female_forearm_posterior_muscles



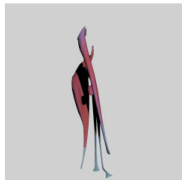

female_forearm_posterior_muscles



female_hand_musclesL



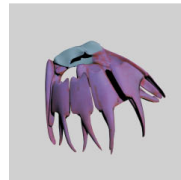

female_hand_musclesR



female_head_neck



female_pelvic_muscles



female_shin_anterior_musclesL



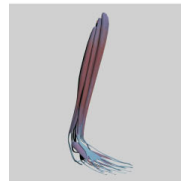

female_shin_anterior_musclesR



female_shin_posterior_musclesL



female_shin_posterior_musclesR



female_shoulder_arm_musclesL



female_shoulder_arm_musclesR



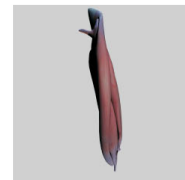

female_thigh_anterior_musclesL



female_thigh_anterior_musclesR



female_thigh_inner_musclesL



female_thigh_inner_musclesR



female_thigh_posterior_musclesL

female_thigh_posterior_musclesR

Female\Nerves



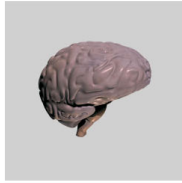

female_brain



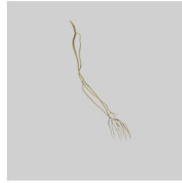

female_nerves_armL



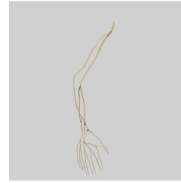

female_nerves_armR



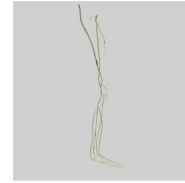

female_nerves_legL



female_nerves_legR



female_spinal_cord

Female\Reproductive



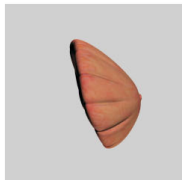

female_mammaryL



female_mammaryR



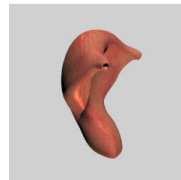

female_vagina_uterus

Female\Sensory



female_ear_cochleaL



female_ear_cochleaR



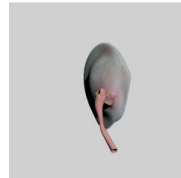

female_ear_inner_outer_L



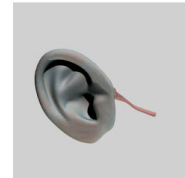

female_ear_inner_outer_R



female_ear_ossiclesL



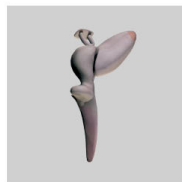

female_ear_ossiclesR



female_ear_tympanic_membraneL



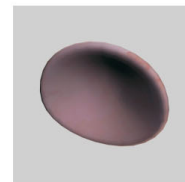

female_ear_tympanic_membraneR



female_ear_vestibulocochlear_nerv



female_ear_vestibulocochlear_nerv



female_eye_corneaL



female_eye_corneaR



female_eye_lacrimall



female_eye_lacrimaR



female_eye_lensL



female_eye_lensR



female_eye_musculatureL



female_eye_musculatureR

female_eye_sclera_optic_nerveL



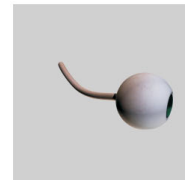

female_eye_sclera_optic_nerveR

Female\Skeleton



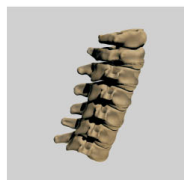

female_cervical_veribrae



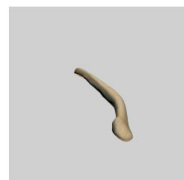

female_clavicleL



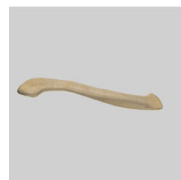

female_clavicleR



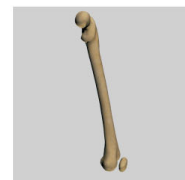

female_femurL



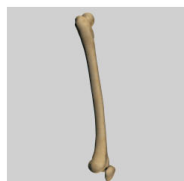

female_femurR



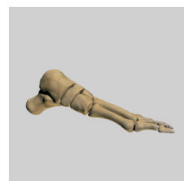

female_footL



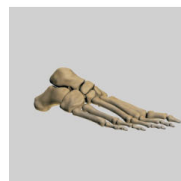

female_footR



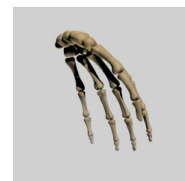

female_handL



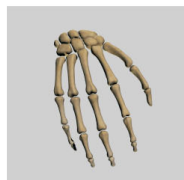

female_handR



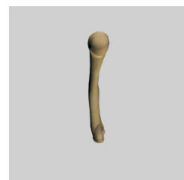

female_humerusL



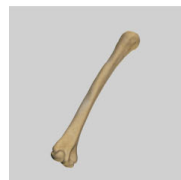

female_humerusR



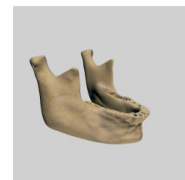

female_jaw



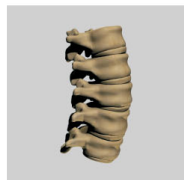

female_lumbar_veribrae



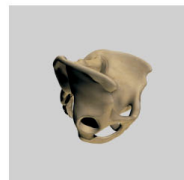

female_pelvis



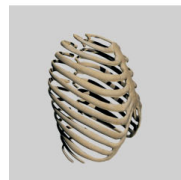

female_ribcage



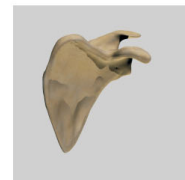

female_scapulaL



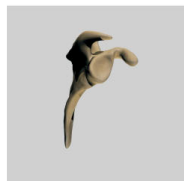

female_scapulaR



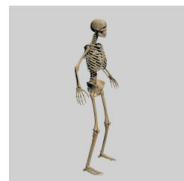

female_skeleton_full



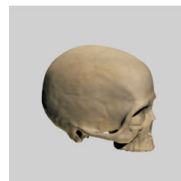

female_skull_hi



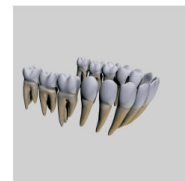

female_teeth_lower



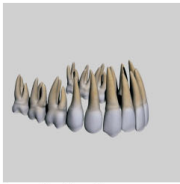

female_teeth_upper



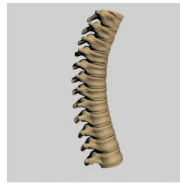

female_thoracic_vertebrae



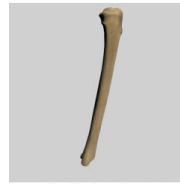

female_tibia_fibulaL



female_tibia_fibulaR



female_ulna_radiusL



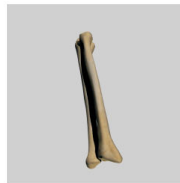

female_ulna_radiusR

Female\Urinary



female_kidney_L



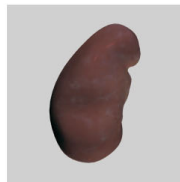

female_kidney_R



female_ureter_L

female_ureter_R

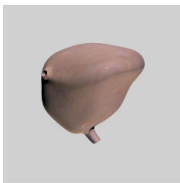

female_urinary_bladder

Male\Cardio_Vascular



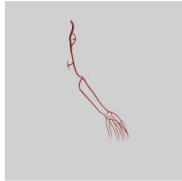

male_arteries_armL



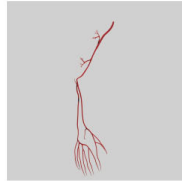

male_arteries_armR



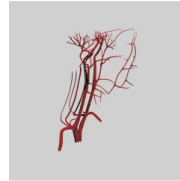

male_arteries_head_thoracic



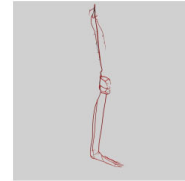

male_arteries_legL



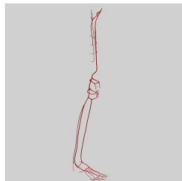

male_arteries_legR



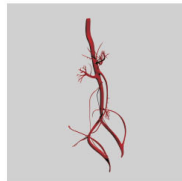

male_arteries_torso



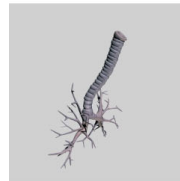

male_bronchus



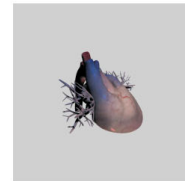

male_heart



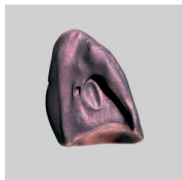

male_lung_L



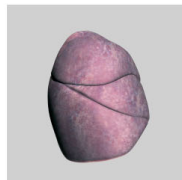

male_lung_R



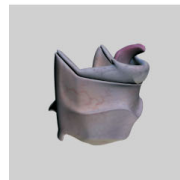

male_trachea



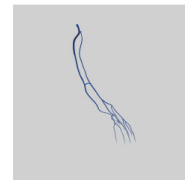

male_veins_armL



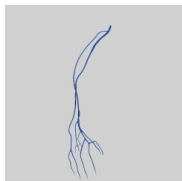

male_veins_armR



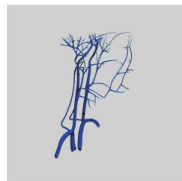

male_veins_head_thoracic



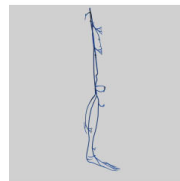

male_veins_legL



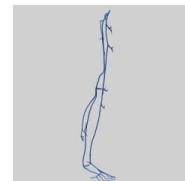

male_veins_legR

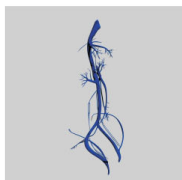

male_veins_torso

Male\Digestive



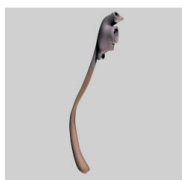

male_esophagus



male_gall_bladder



male_large_intestine



male_liver



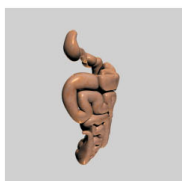

male_small_intestine



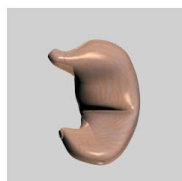

male_stomach



male_tongue

Male\Endocrine



male_adrenal_glands



male_pancreas



male_pineal_gland



male_pituitary_gland



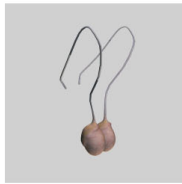

male_testicles

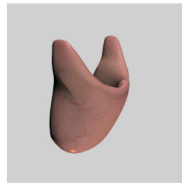

male_thyroid_gland

Male\Lymphatic



male_lymph_nodes_hi



male_spleen



male_thymus

male_tonsils

Male\Musculature



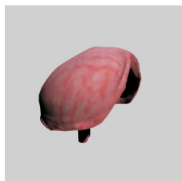

male_abdominal_diaphragm



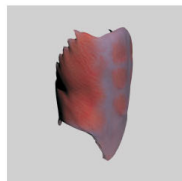

male_abdominal_external



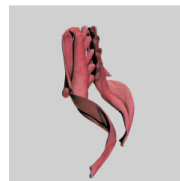

male_abdominal_internal



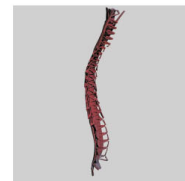

male_back_deep



male_back_intermediate



male_back_superficial



male_cartilage_ligaments_armL



male_cartilage_ligaments_armR



male_cartilage_ligaments_legL



male_cartilage_ligaments_legR



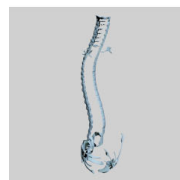

male_cartilage_ligaments_torso



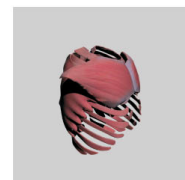

male_chest



male_face



male_foot_musclesL



male_foot_musclesR



male_forearm_anterior_musclesL



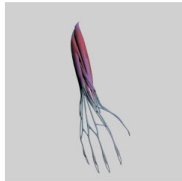

male_forearm_anterior_musclesR



male_forearm_deep_musclesL



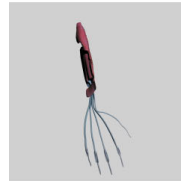

male_forearm_deep_musclesR



male_forearm_posterior_musclesL



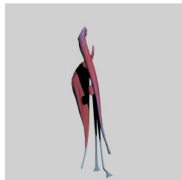

male_forearm_posterior_musclesR



male_hand_musclesL



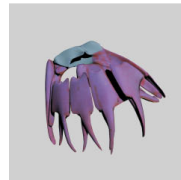

male_hand_musclesR



male_head_neck



male_pelvic_muscles



male_shin_anterior_musclesL



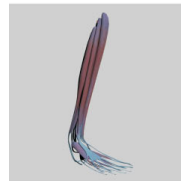

male_shin_anterior_musclesR



male_shin_posterior_musclesL



male_shin_posterior_musclesR



male_shoulder_arm_musclesL



male_shoulder_arm_musclesR



male_thigh_anterior_musclesL



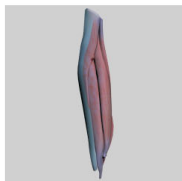

male_thigh_anterior_musclesR



male_thigh_inner_musclesL



male_thigh_inner_musclesR



male_thigh_posterior_musclesL



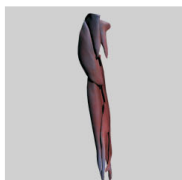

male_thigh_posterior_musclesR

Male\Nerves



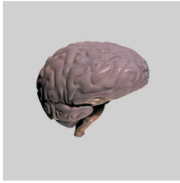

male_brain



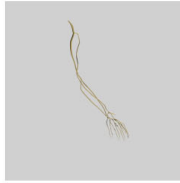

male_nerves_armL



male_nerves_armR



male_nerves_legL

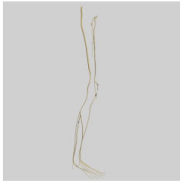

male_nerves_legR



male_spinal_cord

Male\Reproductive



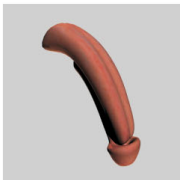

male_penis

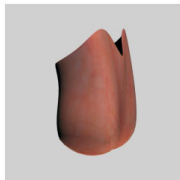

male_scrotum

Male\Sensory



male_ear_cochleaL



male_ear_cochleaR



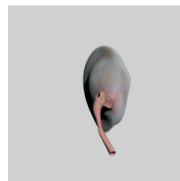

male_ear_inner_outer_L



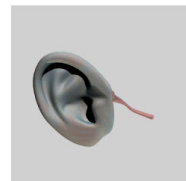

male_ear_inner_outer_R



male_ear_ossiclesL



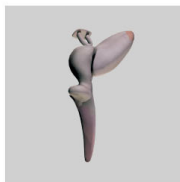

male_ear_ossiclesR



male_ear_tympanic_membraneL



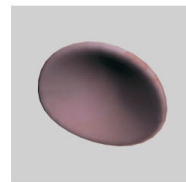

male_ear_tympanic_membraneR



male_ear_vestibulocochlear_nerveL



male_ear_vestibulocochlear_nerveR



male_eye_corneaL



male_eye_corneaR



male_eye_lacrimall



male_eye_lacrimalR



male_eye_lensL



male_eye_lensR



male_eye_musculatureL



male_eye_musculatureR

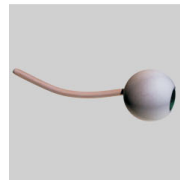

male_eye_sclera_optic_nerveL



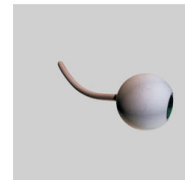

male_eye_sclera_optic_nerveR

Male\Skeleton



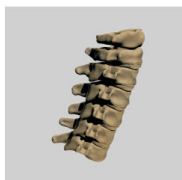

male_cervical_vertebrae



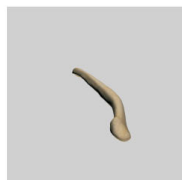

male_clavicleL



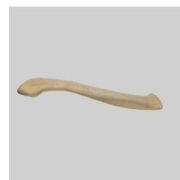

male_clavicleR



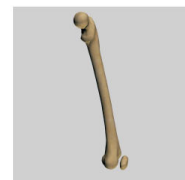

male_femurL



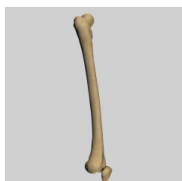

male_femurR



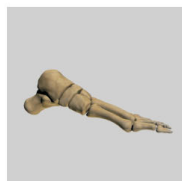

male_footL



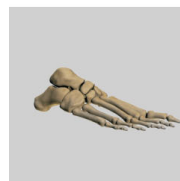

male_footR



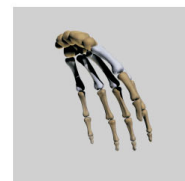

male_handL



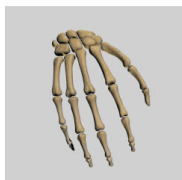

male_handR



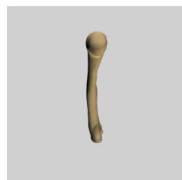

male_humerusL



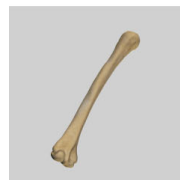

male_humerusR



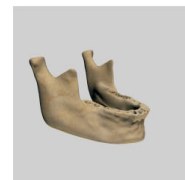

male_jaw



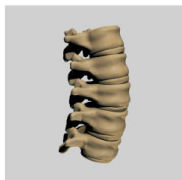

male_lumbar_vertebrae



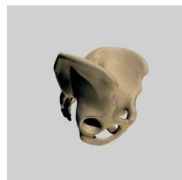

male_pelvis



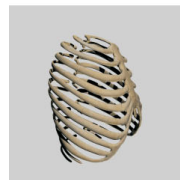

male_ribcage



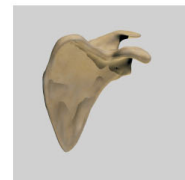

male_scapulaL



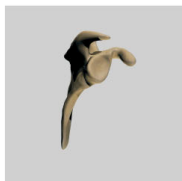

male_scapulaR



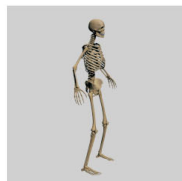

male_skeleton_full



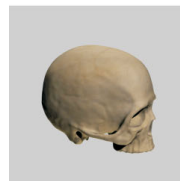

male_skull_hi



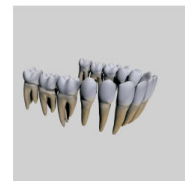

male_teeth_lower

Dosch 3D: Human Anatomy

Male



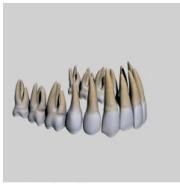

male_teeth_upper



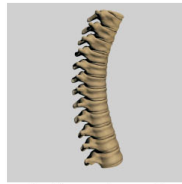

male_thoracic_vertibrae



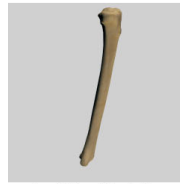

male_tibia_fibulaL



male_tibia_fibulaR



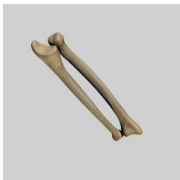

male_ulna_radiusL



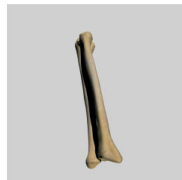

male_ulna_radiusR

Male\Urinary



male_kidney_L



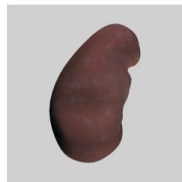

male_kidney_R



male_prostate_gland



male_ureter_L



male_ureter_R



male_urethra



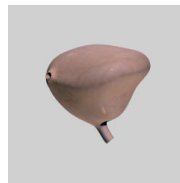

male_urinary_bladder